Original Article

A Survey of Oral and Maxillofacial Biopsies Over a 23-year Period in the Southeast of Iran

Mahsa Kalantari¹, DDS, MScD; Aida Alavi Samani², DDS;

¹ Dept. of Oral and Maxillofacial Pathology, Oral and Dental Diseases Research Center, Kerman Dental School, Kerman University of Medical Sciences, Kerman, Iran.

² Private Dentist, Student Research Committee, Kerman Dental School, Kerman University of Medical Sciences, Kerman, Iran.

KEY WORDS	ABSTRACT
Biopsy;	Statement of the Problem: The prevalence of oral and maxillofacial lesions differs in
Prevalence;	various populations and is an important concern for health care providers.
Pathology;	Purpose: The present study aimed to evaluate the relative frequency and distribution of oral
Oral;	and maxillofacial lesions in patients referred to the Department of Oral and Maxillofacial
Iran;	Pathology, Kerman Faculty of Dentistry in southeast Iran.
	Materials and Method: In the present retrospective study, the collected data consisted of
	age, gender, lesion location, and the clinical and histopathological diagnoses of all the biop-
	sy samples diagnosed in 23 years (1997–2020). The data were analyzed with SPSS 22,
	using the chi-squared test and ANOVA ($p < 0.05$).
	Results: From 2092 lesions with a definite diagnosis, 1202 (57.5%) and 890 (42.5%) cases
Received: 12 April 2021;	belonged to female and male patients, respectively. The mean age of the subjects was
Revised: 17 July 2021; Accepted: 29 August 2021;	39.06±17.71 years, and the most frequent location of the lesions was the buccal mucosa
	(25.2%). The frequencies and number of non-neoplastic lesions, neoplasms, and premalig-
Copyright © Journal of Dentistry	nant lesions were 84% (n=1758), 13.3% (n=278), and 2.7% (n=56), respectively. Reactive
This is an Open Access article distributed under the terms of	lesions were the most common cases, with 34.6% (n=724), and lichen planus was the most
the Creative Commons At-	frequent lesion with 18.1% (n=379). Squamous cell carcinoma was the most frequent lesion
tribution- Non Commercial 4.0 Unported License,	in patients >70 years of age (27.6 %).
(http://cre-ativecommons.org/	Conclusion: The present study provided useful data on the frequency and distribution of
licenses /by/4.0/) which permits unrestricted use,	oral lesions over 23 years and made it possible to compare its results with those of studies
distribution, and reproduction	carried out in other countries. Non-neoplastic lesions were the most common category, and
in any medium, provided the original work is properly	lichen planus, pyogenic granuloma, and irritation fibroma were the most frequent lesions in
cited.	descending order.

Corresponding Author: Alavi Samani A, Kerman Dental School, Kerman University of Medical Sciences, Kerman, Iran. Tel: +98- 3432118071 Email: aidasamani@yahoo.com

Cite this article as: Kalantari M, Alavi Samani A. A Survey of Oral and Maxillofacial Biopsies Over a 23-year Period in the Southeast of Iran. J Dent Shiraz Univ Med Sci. September 2022; 23(3):298-306.

Introduction

The oral and maxillofacial areas can be affected by a wide variety of lesions with different origins and characteristics [1]. Although it is sometimes possible to reach a clinical diagnosis based on clinical examinations, in the majority of cases, it is necessary to carry out further evaluations, including biopsies. Histopathological evaluation is the gold standard to reach a definitive diagnosis and render proper treatment to patients [2-4]. Given the wide range of oral and maxillofacial lesions, it is necessary for the oral healthcare specialists, including general dental practitioners, to have adequate knowledge on the clinical and demographic characteristics of these lesions because some of the benign lesions in this area might exhibit similar clinical or radiographic manifestations and might even resemble malignant lesions [5-7]. Unlike dental and periodontal lesions about which dentists have adequate knowledge, the diagnosis

of some oral and maxillofacial lesions might pose a challenge. Therefore, collecting the data on biopsied lesions not only can increase knowledge about the prevalence and distribution of these lesions in the Iranian population but also can emphasize the lesions that oral healthcare specialists might encounter in their routine practice at a higher frequency [8-10].

Several studies have reported the relative prevalence of biopsied lesions of the oral and maxillofacial regions in different parts of the world. However, the majorities of these reports have been confined to a specific age group or a specific group of lesions, or have been based on clinical examinations without histopathological evaluations. Limited studies on histopathological diagnosis that included a full complement of oral lesions and patients in all age groups have been carried out on oral and maxillofacial lesions all over the world [11-22].

Considering the importance of knowledge about the epidemiologic properties of oral and maxillofacial lesions, and the early diagnosis and management of these lesions in each geographical location, the present study aimed to evaluate all the samples diagnosed in the Department of Oral and Maxillofacial Pathology of Kerman Faculty of Dentistry, in Kerman Province, as the largest province in Iran, over 23 years.

Materials and Method

The present retrospective study was carried out on the biopsies taken from July 1997 to July 2020 from the patients referred to the Department of Oral and Maxillo-facial Pathology, which had undergone histopathological evaluations. The Ethics Committee of Kerman University of Medical Sciences approved the protocol of the study under the code K.97.285.

The demographic data of the patients were collected from the database of the Department, which included age, gender, and other data on the location of the lesions, the clinical and histopathological diagnosis. The samples related to the repetition of the biopsies, which had already been diagnosed (e.g. for the excisional biopsy of a lesion that had already been diagnosed by using an incisional biopsy) were excluded. In addition, samples with descriptive and non-definitive diagnoses and normal tissues were excluded.

Based on the histopathological diagnosis, the lesions were categorized into three main groups of non-neoplas-

tic, neoplastic, and premalignant lesions. Then the nonneoplastic lesions were divided into eight subgroups including reactive lesions, infectious and non-specific inflammatory lesions, cystic lesions (odontogenic or non- odontogenic), pigmented lesions, osseous lesions, salivary glands lesions, tooth-related and periodontiumrelated lesions, and immune system-related lesions. The neoplastic lesions were divided into two subgroups including benign (odontogenic and non-odontogenic) and malignant. The data were analyzed with SPSS 22, using the chi-squared test, ANOVA, and post hoc tests at a significance level of p < 0.05.

Results

Of 2329 samples, 45 samples were excluded due to the observation of normal tissue in microscopic evaluations, and 192 were excluded due to indefinite diagnosis or repetition of the biopsy from a previous lesion. The final sample size consisted of 2092 biopsies, of which 1202 (57.5%) and 890 (42.5%) had been taken from female and male patients, respectively (with a 1.3:1 female-to-male ratio). The mean age of the patients was 39.06 ± 17.71 years, with an age range of 7 months to 105 years. The majority of the patients (18%) were in their fourth decade of life.

In terms of the classification of the histopathological diagnosis, 1758 cases (84%) were non-neoplastic lesions, 278 cases (13.3%) were neoplastic lesions, and 56 cases (2.7%) were premalignant lesions. The non-neoplastic lesions were more common in female subjects compared to neoplastic and premalignant lesions, and the difference was significant (p= 0.026). The mean age of the patients with premalignant lesions was higher than that of patients with neoplastic and non-neoplastic lesions; neoplastic lesions were detected in patients with a higher mean age compared to non-neoplastic lesions (p< 0.001).

The most common areas affected were the buccal mucosa (n=529), the mandible (n=265), and the maxillary gingiva (n=215). The other areas were the mandibular gingiva (n=206), the tongue (n=199), the maxilla (n=196), the labial mucosa (n=147), the vestibule (n=96), the palate (n=87), the alveolar ridge (n=69), the floor of the mouth (n=20), the alveolar socket (n=14), the skin (n=12), and the salivary glands (n=8). In 29 cases, the data were missing about the location of the

Table 1: The frequencies of the lesions in three main groups in terms of age, mean age, and the most common location								
Lesion	No. (%)	Ger	nder	Mean age	The most common location			
	INU. (70)	Male	Female	Mean age				
Neoplastic	278 (13.3%)	130 (6.2%)	148 (7.1%)	45.12±16.32	Tongue (19.6%)			
Non-neoplastic	1758 (84%)	730 (34.9%)	1028 (49.1%)	37.85±17.12	Buccal mucosa (25.7%)			
Premalignant	56 (2.7%)	30(1.4%)	26 (1.3%)	49.51±12.77	Buccal mucosa (44.6%)			

lesion. The buccal mucosa was the most common area of involvement for the non-neoplastic and premalignant lesions; however, the tongue was affected by the neoplastic lesions at a significantly higher rate (p<0.05). Table 1 presents the distribution of the lesions in the three main groups in terms of gender, age, and the most common location of involvement.

Non-neoplastic lesions

The most prevalent subgroups of non-neoplastic lesions were reactive lesions (n=724), immune system-related lesions (n=433), cysts (n=284) (including 271 odontogenic and 13 non-odontogenic cyst), tooth- and periodontal tissue-related lesions (n=93), infectious and non-specific inflammatory lesions (n=72), osseous lesions (n=53), salivary glands lesions (n=5), and pigmented lesions (n=48). Lichen planus (n=379), pyogenic granuloma (n=212), and irritation fibroma (n=201) were the most prevent non-neoplastic lesions in descending order. Table 2 presents the 5 most prevalent lesions in each subgroup of non-neoplastic lesions in terms of gender, age, and the most common area(s) affected.

Neoplastic lesions

Of 278 neoplastic cases in the present study, 166 cases (59.7%) were benign, and 112 (40.3%) were malignant. There were no significant differences in the distribution of benign and malignant neoplasms between the male and female patients (p= 0.6). However, benign odontogenic neoplasms were significantly more prevalent in female patients compared to male patients (p= 0.05).

The majority of benign neoplasms (n=138) were non-odontogenic, and a minority of them (n=28) were odontogenic. Of all the non-odontogenic benign tumors, squamous papilloma (n=42) and acquired melanocytic nevus (n=17) were the most frequent lesions; of all the benign odontogenic tumors, ameloblastoma (n=11) and odontoma (n=9) were the most common ones.

Of 112 malignant neoplasms evaluated in the present study, squamous cell carcinoma (SCC) was the most prevalent one with 82 cases, and odontogenic carcinosarcoma, olfactory neuroblastoma, and plasmacytoma were the least frequent ones with one case each.

300

Table 3 presents the gender and age distributions and the most common location of involvement for the five most common lesions in each subgroup of neoplastic lesions.

Premalignant lesions

Of 56 premalignant lesions evaluated in the present study, 55 cases were dysplastic epithelium related to leukoplakia or erythroplakia, and one case was actinic cheilitis. The most frequent location of involvement for premalignant lesions was the buccal mucosa, with 25 cases (44.6%) (Table 4).

Ten most common lesions in terms of age and gender

A wide range of lesions affecting the oral and maxillofacial region was observed in the present study (106 different lesions). The most commonly reported lesions in the histopathological evaluations were lichen planus (18.1%), pyogenic granuloma (10.1%) and irritation fibroma (9.6%). Figures 1, 2 and 3 present the frequencies of 10 most common lesions in microscopic evaluations separately in male and female patients. Evaluation of the most common lesions in terms of age decades showed that the dentigerous cyst and pyogenic granuloma were the most common lesions in the first and second decades of life, respectively. The most frequent lesions in the third to the seventh decades of life and the eighth and ninth decades of life were lichen planus and SCC, respectively. In addition, in 1224 cases (58.5%), there was an agreement between the clinical and histopathological evaluations; the agreement in the case of mucocele, lichen planus, and epulis fissuratum was higher compared to other lesions with 89.2%, 88.9%, and 88.7%, respectively.

Discussion

Studies on the frequency of oral and maxillofacial lesions are an essential aspect of oral healthcare programs and provide epidemiologic data on the distribution of these lesions in different populations [23-24]. In the present retrospective study, 2092 oral and maxillofacial biopsies were evaluated. Evaluation of the data showed a higher frequency of these lesions in female subjects **Table 2:** The gender and age distribution and the most common locations of involvement of non-neoplastic lesions (five most prevalent lesions in each subgroup)

		Gender				
Lesion	No. (%)		Female	Mean age	Age range	The most common location
				ctive lesions		
Pyogenic granuloma	212 (29.3%)	71	141	33.46±15.66	6-70	Maxillary gingiva (34%)
Irritation fibroma	201 (27.8%)	77	124	38.69±15.43	6-77	Buccal mucosa (37.3%)
Peripheral ossifying fibroma	83 (11.3%)	38	45	26.65±11.69	4-59	Maxillary gingiva (54.2%)
Hyperkeratosis	78 (10.8%)	51	27	47.62±14.39	4-81	Buccal mucosa (55.1%)
Epulis fissuratum	71 (9.8%)	24	47	58.76±14.23	6-105	Vestibule (97.2%)
Immune-mediated lesions	() () (0)(0)		.,	000020020	0 100	() () () () () () () () () () () () () (
Lichen planus	379(87.5%)	135	244	44.99±13.91	10-81	Buccal mucosa (71.5%)
Pemphigus vulgaris	39 (9%)	16	23	36.87±11.28	31-64	Buccal mucosa (35.9%)
Cicatricial pemphigoid	11 (2.5%)	5	6	46.50±6.73	24-78	Mandibular gingiva (45.5%)
Erythema multiform	3 (0.7%)	2	1	26.66±13.57	14-41	Labial mucosa (33.3%)
Lupus erythematosus	1 (0.2%)	0	1	43	-	Buccal mucosa (100%)
Odontogenic cysts	1 (0.270)	0	1			Duccar mucosa (10070)
Radicular cyst	160(58.9%)	88	72	31.44±15.60	6-75	Mandible (53.1%)
Dentigerous cyst	59 (21.9%)	25	34	18.05 ± 14.54	2-58	
Odontogenic keratocyst		23 16		18.05 ± 14.54 32.35 ± 12.83	2-38 16-71	Mandible (59.3%)
Unicystic ameloblastoma	31 (11.5%)		15	32.33 ± 12.83 32.43 ± 13.80		Mandible (71%)
	7 (2.6%)	1 4	6 2		16-55	Mandible (100%)
Calcifying odontogenic cyst	6 (2.2%)	4	2	34.01±24.54	12-75	Maxilla (83.3%)
Tooth- and periodontal-related		20	10	22.44.12.05	14.62	
Periapical granuloma	72 (78%)	29	43	33.44±12.95	14-63	Maxilla (55.6%)
Periodontitis	8 (8.8%)	4	4	41.42±10.37	30-58	Mandibular gingiva (62.5%)
Dental follicle	7 (6.6%)	2	5	27.75±10.68	15-38	Mandible (85.7%)
Gingival fibromatosis	4 (4.4%)	1	3	15.25±7.13	8-25	Maxillary gingiva (50%)
Plasma cell gingivitis	1 (1.1%)	0	1	20	-	Mandibular gingiva (100%)
Inflammatory and infectious le						
Nonspecific ulcer	26 (36.1%)	7	19	49.01±18.43	14-79	Tongue (26.9%)
Chronic inflammation	26 (36.1%)	11	15	35.02±13.67	13-60	Maxillary gingiva (26.9%)
Granulation tissue	7 (9.7%)	3	4	33.60±19.15	13-65	Maxillary gingiva (28.6%)
Granulomatous lesions	3 (4.2%)	2	1	32.33±17.38	19-52	Labial mucosa (100%)
Aphthous	3 (4.2%)	3	0	24.33±11.59	11-32	Buccal mucosa (66.7%)
Non-odontogenic cysts						
Nasopalatine duct cyst	6 (54.5%)	2	4	50.12±14.17	31-70	Maxilla (83.31%)
Epidermoid cyst	3 (27.3%)	1	2	30.66±7.09	23-37	Skin (100%)
Lymphoepithelial cyst	2 (18.21%)	1	1	43.50±26.16	25-63	Tongue (50%)
Pigmented lesions						
Melanotic macula	23 (47.9%)	4	19	42.43±14.79	20-87	Labial mucosa (26.1%)
Amalgam tattoo	13 (27.1%)	6	7	40.15±13.83	21-58	Alveolar ridge (30.8%)
Exogenic pigmentation	8 (16.7%)	2	6	46.12±15.85	19-68	Buccal mucosa (37.5%)
Focal melanosis	2 (4.2%)	0	2	46.50±13.43	37-56	Buccal mucosa (100%)
Blue nevus	2 (4.2%)	1	1	40.50 ± 40.30	12-69	Palate (100%)
Osseous lesions						
Central giant cell granuloma	26 (49.1%)	9	17	28.04±19.01	1-67	Mandible (57.7%)
Osteomyelitis	10 (18.9%)	6	4	32.31±17.56	6-55	Mandible (80%)
Cemento-osseous dysplasia	6 (11.3%)	1	5	34.83±13.52	22-50	Mandible (83.3%)
Traumatic bone cyst	4 (7.5%)	1	3	34.50±13.52	22-51	Mandible (100%)
Fibrous dysplasia	4 (7.5%)	2	2	20.01±9.55	10-33	Maxilla (50%) and Mandible (50%)
Salivary gland lesions	. ,					
Mucocele	37 (69.8%)	20	17	21.65±10.34	4-42	Labial mucosa (83.8%)
Sialoadenitis	6 (11.3%)	2	4	39.83±10.53	29-54	Salivary glands (66.7%)
Sjögren syndrome	4 (7.5%)	2	2	52.33±11.29	40-62	Salivary glands (75%)
Salivary duct cyst	2 (3.8%)	2	0	45.50±24.78	28-63	Labial mucosa (50%) and Palate (50%)
Cheilitis glandularis	2 (3.8%)	$\overline{0}$	2	47.50±30.41	26-69	Labial mucosa (100%)

compared to male subjects, consistent with other reports [7-10,12]. Evaluation of the number of biopsies in terms of the different decades of life showed that the majority of the lesions had been diagnosed in the fourth decade of life, consistent with the results of studies in Ghana

[13] and Jordan [7]. In the present study, reactive lesions were reported as the most prevalent subgroup (31.1%), in line with the majority of previous studies [7,10,12,14]. Since the oral cavity is subject to various traumatic and irritating agents, such a finding is expect**Table 3:** The gender and age distribution and the most common locations of involvement of neoplastic lesions (five most prevalent lesions in each subgroup)

Lesion	No. (%)	Gender		Maanaga	A co ronco	The most common location	
Lesion	NO. (70)	Male	Female	Mean age	Age range	The most common location	
Benign non-odontogenic							
Squamous papilloma	42 (30.4%)	24	18	35.60±18.92	5-70	Palate (28.6%)	
Acquired melanocytic nevus	17 (12.3%)	6	11	33.80±14.41	16-59	Buccal mucosa (23.5%)	
Lipoma	16 (11.6%)	7	9	51.06 ± 15.01	7-72	Buccal mucosa (62.5%)	
Giant cell fibroma	14 (10.1%)	6	8	38.70±22.14	2-76	Buccal mucosa (42.9%)	
Pleomorphic adenoma	10 (7.2%)	5	5	8.75±16.92	25-67	Palate (70%)	
Benign odontogenic							
Ameloblastoma	11 (39.2%)	3	8	45.20±15.28	27-72	Mandible (72.7%)	
Odontoma	9 (32.1%)	2	7	25.66 ± 24.42	2-61	Maxilla (55.6%)	
Odontogenic myxoma	4 (14.2%)	1	3	26.50±3.69	23-31	Maxilla (50%) and Mandible (50%)	
Central odontogenic fibroma	2 (7.1%)	2	0	26.87±19.01	16-54	Mandible (100%)	
Adenomatoid odontogenic tumor	2 (7.1%)	1	1	25	-	Maxilla (50%) and Mandible (50%)	
Malignant							
Squamous cell carcinoma	82 (73.2%)	38	44	58.50±16.19	15-92	Tongue (39%)	
Verrucous carcinoma	5 (4.5%)	3	2	66.60±23.58	35-88	Vestibule (60%)	
Adenoid cystic carcinoma	4 (3.6%)	0	4	49.75±23.78	32-83	Palate (66.7%)	
Osteosarcoma	4 (3.6%)	0	4	20.77±5.73	16-29	Maxilla (50%) & mandible (50%)	
Mucoepidermoid carcinoma	3 (2.7%)	2	1	57.06 ± 4.61	16-83	Palate (66.7%)	

ed [25-26]. In this group, pyogenic granuloma was the most common lesion (9.1% of all the lesions). Although some studies have reported a similar finding [19,14], the majority of studies have reported irritation fibroma as the most common reactive lesion [6-7,11-12]. In addition, pyogenic granuloma had the highest prevalence in female patients and the maxillary gingiva, in agreement with the results of previous studies [10,14].

Immune system-related lesions were the second most prevalent subgroup in the present study (18.6%). Lichen planus was the most common lesion in this subgroup and the most common lesion of all the lesions. In line with the results of studies in the United Kingdom [6] and Kuwait [11], lichen planus was more common in female patients and the buccal mucosa. Evaluation of similar articles shows significant variations in the arrangement of common subgroups.

In a study by Monterio *et al.* [12], cystic lesions constituted the second most common subgroup of lesions; in studies by Ali *et al.* [11] and in a study by Alkhateeb *et al.* [7], inflammatory lesions, and in a study by Jones and Franklin [6], tooth-related lesions were the second most common subgroups. It appears that one of the reasons for these differences is the use of different classification systems in different studies. A

search in the literature did not show any two studies that have used a similar classification system for lesions. In addition, ethnic and geographical variations, differences in sample sizes, and the mechanism of referrals of the patients might cause these differences [27].

In the present study, lichen planus was the most frequent lesion; however, none of the similar studies has reported such a finding. Pyogenic granuloma [10,14], irritation fibroma [6-7, 11-12], and radicular cyst [28] have been reported as the most frequent lesions in other studies; only a study by Hatem et al. [10] reported lichen planus as the second most common lesion. It should be noted that the therapeutic centers send the samples to the oral pathology centers, and these treatment centers are significantly different from each other. Since patients with various mucosal lesions from southeast Iran are referred to the Department of Oral Medicine, Faculty of Dentistry, Kerman University of Medical Sciences, a considerable proportion of the biopsies received in this department are mucosal lesions; therefore, the samples are significantly different from the samples in an oral pathology center in a hospital, where the samples comprise a higher proportion of neoplastic lesions in an oral pathology center in a hospital, where the samples comprise a higher proportion of neoplastic

Table 4: The gender and age distribution and the most common locations of involvement of premalignant lesions

Logion	No. (%)	Gender		Moon ogo	A	The most common location
Lesion		Male	Female	Mean age	Age range	The most common location
Dysplastic epithelium	55 (98.2%)	30	25	49.50±12.89	18-83	Buccal mucosa (45.5%)
Actinic cheilitis	1 (1.8%)	0	1	50	-	Labial mucosa (100%)

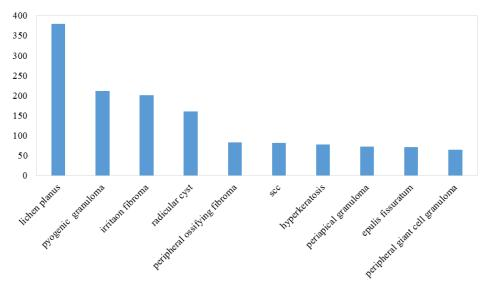

Figure 1: The relative frequencies and distribution of the 10 most common lesions in histological evaluations

lesions. Akinmoladum et al. [26] evaluated the samples in the oral pathology department of a hospital and reported that 51.3% of the cases were benign neoplasms, and 29.6% and 19.1% were malignant neoplasms and reactive lesions, respectively, confirming what was discussed above.

Cystic lesions were the third most common subgroup (12.2%) in the present study. In accord with the majority of previous studies, radicular and dentigerous cysts were the most frequent cystic lesions, in descending order, with a higher frequency in the mandible [6, 10,12,27]. Of all the non-odontogenic cysts, the nasopalatine duct cyst exhibited a higher frequency, consistent with the results of studies in Jordan [7] and Portugal [12].

less frequent than the non-neoplastic lesions. The prevalence of these lesions has been reported in other studies at 9.5% [12] and 27.6% [27] in Brazil, and 14.7% in Kuwait [11]. In the present study, benign neoplasms were more frequent than the malignant lesions, compatible with the results of other studies [10, 14, 26-27]. Squamous papilloma (1.8% of all the lesions) was the most frequent benign neoplasms in the present study. Jones and Franklin [6] and Ali et al. [11] reported similar results; however, Alkhateeb et al. [7] and Monterio et al. [12] reported that squamous papilloma was the second most common benign neoplasm after pleomorphic adenoma. Benign odontogenic tumors comprised 1.1% of all the samples in the present study. The prevalence of these lesions was 2.3% in Kuwait [11] and 3.4% in Lybia [10], which confirms a low prevalen-

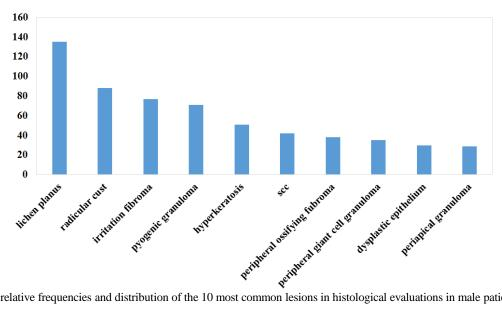

Figure 2: The relative frequencies and distribution of the 10 most common lesions in histological evaluations in male patients

In the present study, neoplastic lesions (11.9%) were

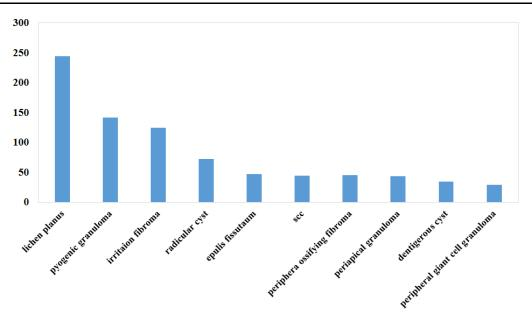

Figure 3: The relative frequencies and distribution of the 10 most common lesions in histological evaluations in female patients

ce of these lesions. In the present study, similar to in the results yielded by the studies of Franklin and Jones [6] and Hatem *et al.* [10], ameloblastoma was the most prevalent odontogenic tumor, with a higher prevalence in the mandible.

In the present study, malignant neoplasms comprised 4.8% of all the lesions. The prevalence of malignant neoplasms in other studies has been different, with 1.9% in a study by Mendez *et al.* [27], 7.6% in a study by Ali *et al.* [11] and 15% in a study by Monterio *et al.* [12]. The most frequent malignancy in the present study was SCC, with 3.5% of all the lesions, consistent with other studies. The most common location affected by SCC was the tongue, with a mean age of 58.5 years of the patients, in line with previous studies [6,10-12, 26-27]. Of all the malignant salivary gland neoplasms, adenoid cystic carcinoma and mucoepidermoid carcinoma exhibited the highest prevalence, in agreement with the results of studies in Brazil [9] and Portugal [12].

In the present study, premalignant lesions comprised 2.4% of all the lesions, which is compatible with the 2.4% prevalence reported by Mendez *et al.* [27] and 5.1% reported by Monterio *et al.* [12]. In studies carried out in Lybia [10], Brazil [12], and Spain [28], similar to the present study, epithelial dysplastic lesions related to leukoplakia or erythroplakia were reported as the most prevalent premalignant lesions, with a higher frequency in male subjects compared to female subjects. In addition, a higher prevalence of SCC, compared to dysplastic epithelial lesions, indicates the importance of the

diagnosis of suspected oral lesions. It has generally been accepted that oral malignant lesions usually arise from an identifiable premalignant lesion. Insufficient attention of some of the dental practitioners in carrying out a thorough examination of the oral cavity might explain the delay in the identification of such lesions. Their negligence to refer patients with suspected oral lesions to oral and maxillofacial surgeons for further evaluations might be another possible reason for the delayed diagnosis of these lesions. On the other hand, the majority of patients visit a physician only when they have pain, and since oral cancers are painless in the early stages of development, oral malignant lesions are diagnosed late [12,27].

Conclusion

Generally, the majority of the lesions in the present study were non-neoplastic, and lichen planus was the most common lesion among all the lesions. Malignant neoplasms comprised 4.8% of all the lesions, and SCC was the most frequent malignancy (73.2%). The present study not only did provide useful information about the frequency and distribution of oral lesions and assistance for the proper differential diagnosis of these lesions but also carried out a comparison of this prevalence with the data available from other countries.

Acknowledgement

The authors would like to thank Research Committee of Kerman Medical University for their financial support.

This study was approved by the Ethics Committee of Kerman University of Medical Sciences with the code of K.97.285.

Conflict of Interest

The authors declare that they have no conflict of interest.

References

- [1] Melrose RJ, Handlers JP, Kerpel S, Summerlin D, Tomich CJ. The use of biopsy in dental practice. The position of the American Academy of Oral and Maxillofacial Pathology. Gen Dent. 2007; 55: 457-461.
- [2] Yakin M, Jalal JA, Al-Khurri LE, Rich AM. Oral and maxillofacial pathology submitted to Rizgary Teaching Hospital: a 6-year retrospective study. Int Dent J. 2016; 66: 78-85.
- [3] Glickman A, Karlis V. Pediatric benign soft tissue oral and maxillofacial pathology. Oral Maxillofac Surg Clin North Am. 2016; 28: 1-10.
- [4] El-Gehani R, Orafi M, Elarbi M, Subhashraj K. Benign tumors of orofacial region at Benghazi, Libya: A study of 405 cases. J Cranio Maxillofac Surg. 2009; 37: 370-375.
- [5] Reddy R, Davidova L, Bhattacharyya I, Cohen DM, Islam MN, Fitzpatrick SG. Dermatologic lesions submitted to an Oral and Maxillofacial Pathology biopsy service: An analysis of 2487 cases. Head Neck Pathol. 2018; 12: 493-499.
- [6] Jones AV, Franklin CD. An analysis of oral and maxillofacial pathology found in adults over a 30-year period. J Oral Pathol Med. 2006; 35: 392-401.
- [7] Al-Khateeb TH. Benign oral masses in a northern Jordanian population- a retrospective study. Open Dent J. 2009; 3:147-53.
- [8] Al-Maweri SA, Al-Jamaei AA, Al-Sufyani GA, Tarakji B, Shugaa-Addin B. Oral mucosal lesions in elderly dental patients in Sana'a, Yemen. J Int Soc Prev Community Dent. 2015; 5:12-19.
- [9] Corrêa L, Frigerio ML, Sousa SC, Novelli MD. Oral lesions in elderly population: a biopsy survey using 2250 histopathological records. Gerodontology. 2006; 23: 48-54.
- [10] Hatem M, Abdulmajid ZS, Taher EM. Benign orofacial lesions in Libyan population: A 17 years' retrospective study. Open Dent J. 2015; 9: 380-387.
- [11] Ali MA. Biopsied Jaw Lesions in Kuwait: a six-year retrrospective analysis. Med Princ Pract. 2011; 20: 550-555.

- [12] Monteiro LS, Albuquerque R, Paiva A, de la Peña-Moral J, Amaral JB, Lopes CA. A comparative analysis of oral and maxillofacial pathology over a 16-year period, in the north of Portugal. Int Dent J. 2017; 67: 38-45.
- [13] Parkins GE, Armah GA, Tettey Y. Orofacial tumours and tumour-like lesions in Ghana: a 6-year prospective study. Br J Oral Maxillofac Surg. 2009; 47: 550-554.
- [14] Bajracharya D, Gupta S, Ojha B, Baral R. Prevalence of oral mucosal lesions in a tertiary care dental hospital of Kathmandu. JNMA J Nepal Med Assoc. 2017; 56: 362-366.
- [15] Taghavi N, Rajabi M, Mehrdad L, Sajjadi S. A 10-year retrospective study on odontogenic tumors in Iran. Indian J Dent Res. 2013; 24: 220-224.
- [16] Torabi-Parizi M, Pooreslami H, Torabi-Parizi S, Kalantari M. A retrospective study of children and adolescents oral and maxillofacial lesions over a 20-year period in Kerman, Iran. J Oral Health Oral Epidemiol. 2017; 6.
- [17] Siadati S, Seyedmajidi M, Sharbatdaran M. Frequency of different oral lesions in children and adolescents in Babol, Northern Iran. Caspian J Intern Med. 2013; 4: 773-776.
- [18] Silva LP, Leite RB, Sobral APV, Arruda JA, Oliveira LV, Noronha MS. Oral and Maxillofacial lesions diagnosed in older people of a Brazilian Population: A Multicentric Study. Am Geriatr Soc. 2017; 65: 1586-1590.
- [19] Razavi SM, Sajadi S. Epidemiological Study of Oral and Perioral Cancers in Isfahan. DRJ. 2007; 4: 18-25.
- [20] Dovigi EA, Kwok EY, Eversole LR, Dovigi AJ. A retrospective study of 51,781 adult oral and maxillofacial biopsies. J Am Dent Assoc. 2016; 147: 170-176.
- [21] Lapthanasupkul P, Juengsomjit R, Klanrit P, Taweechaisupapong S, Poomsawat S. Oral and maxillofacial lesions in a Thai pediatric population: a retrospective review from two dental schools. J Med Assoc Thai. 2015; 98: 291-297.
- [22] Saleh SM, Idris AM, Vani NV, Tubaigy FM, Alharbi FA, Sharwani AA, et al. Retrospective analysis of biopsied oral and maxillofacial lesions in South-Western Saudi Arabia. Saudi Med J. 2017; 38: 405-412.
- [23] Sengüven B, Bariş E, Yildirim B, Shuibat A, Özer Yücel Ö, Museyibov F, et al. Oral mucosal lesions: a retrospective review of one institution's 13-year experience. Turk J Med Sci. 2015; 45: 241-245.
- [24] Almoznino G, Zadik Y, Vered M, Becker T, Yahalom R, Derazne E, et al. Oral and maxillofacial pathologies in young- and middle-aged adults. Oral Dis. 2015; 21: 493-

500.

- [25] Cury PR, Porto LP, dos Santos JN. Oral mucosal lesions in Indians from Northeast Brazil: cross-sectional study of prevalence and risk indicators. Medicine (Baltimore). 2014; 93: 140.
- [26] Akinmoladun VI, Akintububo OB, Adisa AO, Ojo EO, Ayuba D. Evaluation of the histopathology of orofacial lesions in a North-East Nigerian tertiary center. Ann Afr Med. 2013; 12: 105-109.
- [27] Mendez M, Carrard VC, Haas AN. A 10-year study of specimens submitted to oral pathology laboratory analysis: lesion occurrence and demographic features. Braz Oral Res. 2012; 26: 235-241.
- [28] Sixto-Requeijo R, Diniz-Freitas M, Torreira-Lorenzo JC, García-García A, Gándara-Rey JM. An analysis of oral biopsies extracted from 1995 to 2009, in an oral medicine and surgery unit in Galicia (Spain). Med Oral Patol Oral Cir Bucal. 2012; 17: 16-22.