Case Report

Endodontic Treatment of a Maxillary Lateral Incisor with Two Roots; A Case Report with 6 Months Follow-Up

Atefeh Hoseini^a, Abbas Abbaszadegan^a

^a Dept. of Endodontics, School of Dentistry, Shiraz University of Medical Sciences, Shiraz, Iran.

KEY WORDS	ABSTRACT
Maxillary lateral incisor;	Maxillary lateral incisors are widely known to be single rooted with one root canal.
Tooth Root	Although rare cases with root canal variations are being reported in many popula-
	tions, the reports regarding Iranian population is extremely limited. In this report,
	we are presenting the endodontic treatment of a double rooted maxillary lateral
Received December 2013; Received in revised form February 2014; Accepted March 2014.	incisor. These rare root-canal variations should be considered in pretreatment eval-
	uations by clinicians who perform endodontic treatments.
	Corresponding Author: Abbas Abbaszadegan, Dept. of Endodontics, School of Dentistry, Shiraz

Corresponding Author: Abbas Abbaszadegan, Dept. of Endodontics, School of Dentistry, Shiraz University of Medical Sciences, Shiraz, Iran. Tel: +98-6263193-4 Email: dr.abbaszadegan@gmail.com

Cite this article as: Hoseini A. Abbaszadegan A. Endodontic Treatment of a Maxillary Lateral Incisor with Two Roots; A Case Report with 6 Months Follow-Up. J Dent Shiraz Univ Med Sci., December 2014; 15(4): 204-207.

Introduction

Failure to eliminate the biological irritants from infected root canals with a careful preparation and obturation of canal space will eventually lead to an unsuccessful treatment. Furthermore, to access to success in endodontic treatments, a clinician must be aware of all root canal morphologies and their anatomical variations. [1]

Although the latest editions of endodontic textbooks assert that the maxillary lateral incisors have a single root in 100% of the cases, [2-3] reports of twocanalled [1, 4-8] or dual-rooted [1, 9-17] cases are also present in literature. Therefore, an experienced dentist should always consider the possibility of any existing variations such as extra canals or extra roots. Radiological evaluation is one of the most important diagnostic tools to help us in this issue.

In this report, the endodontic treatment and follow-up examination of an uncommon case of maxillary lateral incisor with two roots is presented.

Case Report History

A 16-year-old female patient was referred to the endodontic department at Shiraz dental school with a chief complaint of slight pain in her maxillary right lateral incisor when biting. The patient also reported a history of swelling in her upper right anterior buccal mucosa during the past month.The patient had no abnormal medical history, complicating illnesses or history of trauma.

Clinical Examination

The extra oral examination revealed no abnormal findings (Figure 1). The intraoral examination showed no pathologic signs in the related soft tissue. The buccal vestibule of relevant tooth was also painless to palpation. The tooth had a mobility of 2+ and was painful to percussion.

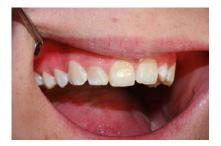

Figure 1: Intraoral view of the maxillary right lateral incisor

Periodontal examination showed the presence of a periodontal pocket with the probing depth of 4mm. The crown of the affected tooth was intact; however it displayed a lingual pit above the cingulum. The result of the thermal tests was negative which confirmed a nonvital pulp.

Radiographic Examination

On the radiographic examination, two roots were de-

tected in her maxillary right lateral incisor with an ovalshaped radiolucency around the roots (Figure 2a). It is also notable that the contralateral incisor was normal and had a single root (Figure 2b). With the aid of Clark's rule (same lingual, opposite buccal) the presence of a buccal and a palatal (the second) root was verified.

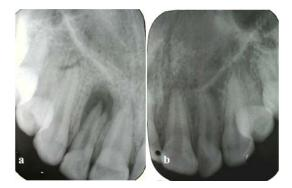

Figure 2: The maxillary right lateral incisor has two roots while the contralateral incisor is single-rooted **a**: Periapical radiographic image of the maxillary right lateral incisor **b**: Periapical radiographic image of the maxillary left lateral incisor sor

Diagnosis

The final diagnosis was made based on both clinical and radiographic examinations. The involved tooth had a primary endodontic lesion with necrotic pulp and acute apical periodontitis.

Treatment options

As a first treatment option, root canal therapy with several follow-up examinations was recommended to the patient. Consequently, in case of treatment failure, apicectomy will be performed. Tooth extraction and implant placement was another possible treatment option. The patient preferred to undergo root canal therapy.

Treatment

The tooth was isolated with a rubber dam. An access cavity was made from the lingual pit using high speed turbine and diamond fissure bur (Dentsply; Maillefer, Baillaigues, Switzerland) under cooling water spray. Since the teeth had a large orifice, the access cavity was prepared with an extra extension toward the palatal surface. This was done to make a straight access to the narrower root canal which was located palatally.

The absence of any vital pulp tissue or bleeding re-confirmed our initial diagnosis. Working length was then determined radiographically with a k-file # 35 (Mani, Japan) for the buccal canal and a k-file # 15 for the palatal root canal (Figure 3a). The working length measurements were also verified by Root ZX electronic apex locator (J Morita Corp; Kyoto, Japan). The root canals were prepared with passive step back technique up to the file #50 for the buccal canal and # 35 for the palatal root canal in the apical, using hand instrumentation. Gates Glidden drills (Dentsply; Maillefer, Baillaigues, Switzerland) were also employed to enlarge middle and coronal parts of the roots.

2.5% sodium hypochlorite was used as an irrigant during preparation. The root canals were dried with sterile paper points (Dentsply, Maillefer, Baillaigues, Switzerland). Calcium hydroxide powder (Henry Schein Company, Melville, NY) was mixed with sterile saline (Darupakhsh Co; Tehran, Iran) in a 6:4 powder/saline ratio to obtain a paste-like consistency. Then, the root canal was filled with Ca (OH)₂ to the working length and tooth was coronally sealed with the temporary filling material (Cavit; 3M ESPE AG, Seefeld, Germany). A week later the patient was recalled. During reexamination, the tooth was completely in a normal condition with no tenderness to percussion.

The root canals were irrigated again, dried and obturated by lateral condensation technique using guttapercha (Aryadent; Tehran, Iran) and AH26 sealer (Dentsply; Maillefer, Baillaigues, Switzerland).

A final radiograph was taken after completing the treatment (Figure 3b). Patient was again recalled after 1 week for permanent restoration with composite resin (EsteliteEQuick; Tokyama Dental Corp, Japan).

The 6-month follow-up examination of the patient revealed no clinical abnormalities. The tooth was completely asymptomatic and did not show any sign of mobility. The recall radiograph showed moderate bone formation in the periapical region (Figure 3c).

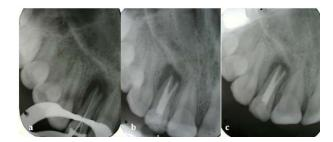

Figure 3: a: Working length determination X-ray b: Post obturation radiograph c: Six months follow-up radiograph

Discussion

Disturbances in the normal development of Hertwig's epithelial root sheath can lead to some dental anomalies like grooves formation, dens in dente, gemination and fusion. These conditions may exhibit an appearance confused with double rooted teeth. [18]

In the present case, the pre-treatment clinical and radiological evaluations did not indicate the presence of any grooves or invaginations in enamel or dentin. Furthermore, the clinical examination apparently ruled out the conditions such as gemination or fusion. It is notable that gemination is where the double crown with a single root is present and the fusion is where a bifid crown with two root canals in a single root is evident. [16] Therefore, the current case is a rare case of double rooted maxillary lateral incisor without any particular morphological anomalies in the crown.

Although the main etiology of this variation is unknown, a disturbance in the development of Hertwig's epithelial root sheath and consequent formation of a horizontal flap is construed. This hypothesis is a main reason for creation of an extra root. [19] Although, the etiologic factor of the pulp necrosis was also unclear, it might be attributed to the previous trauma that patient does not remember.

Considering the 6-month follow-up period, moderate bone formation was seen in the periapical region of the involved tooth. Moreover, the tooth had no abnormal clinical findings at the follow-up examination. It is notable that the surveys evaluating the outcome should be based on both clinical and radiological appraisal. [20] Besides, the evidences of complete healing status after initial treatment canbe display after one year follow-up period [21] and this rate will be increased over the time. [22] Therefore, the follow-up of at least one year is recommended to see the constant healing status.

To properly diagnose and handle the treatment of such cases, thorough radiological evaluations with Clark's rule and taking parallel angle radiographs before and during the endodontic treatments are crucial and strongly recommended. Furthermore, using the new radiographic techniques such as cone beam computed tomography (CBCT) can also be very helpful in identification of anatomical features and variations of the root canal system. [17, 23] It is notable that CBCT is a highresolution three-dimensional X-ray imaging approach and can be very useful in determining the precise location of extra roots. [23]

Conclusion

Variation in the root canal is a possible finding during dental practice. A skillful clinician should have a comprehensive knowledge about any possible complexity or variation in root canal systems to be able to perform a sound treatment and achieve more predictable endodontic results.

Acknowledgements

The authors thank the Vice-Chancellery of Shiraz University of Medical Sciences. Also, we would like to thank Dr. Shahram Hamedani and Dr. Mehrdad Vosooghi for their valuable comments to improve the quality of the paper.

Conflict of Interest

The authors of this manuscript certify that they have no financial or other competing interest concerning this article.

References

- Mohan AG, Rajesh EA, George L, Sujathan, Josy SA. Maxillary lateral incisors with two canals and two separate curved roots. Contemp Clin Dent 2012; 3: 519-521.
- [2] Ingle JI, Bakland LK, Baumgartner J. Endodontics. 6th ed. Hamilton, Ontario: Bc Decker; 2008. p. 160.
- [3] Hargreaves KM, Cohen S, Berman LH. Pathways of The pulp. 10th ed. St. Louis: CV Mosby; 2011. p. 180.
- [4] Thompson BH, Portell FR, Hartwell GR. Two root canals in a maxillary lateral incisor. J Endod 1985; 11: 353-355.
- [5] Hatton JF, Ferrillo PJ Jr. Successful treatment of a twocanaled maxillary lateral incisor. J Endod 1989; 15: 216-218.
- [6] Fabra Campos H. Upper lateral incisor with 2 canals. Endodoncia 1991; 9: 104-108.
- [7] Pereira AJ, Fidel RA, Fidel SR. Maxillary lateral incisor with two root canals: fusion, gemination or dens invaginatus? Braz Dent J 2000; 11: 141-146.
- [8] Shokouhinejad N, Sheykhrezaee MS, Assadian H. Endodontic treatment of two-canalled maxillary central and lateral incisors: a case report. Iran Endod J 2009; 4:

79-80.

- [9] Zillich RM, Ash JL, Corcoran JF. Maxillary lateral incisor with two roots and dens formation: a case report. J Endod 1983; 9: 143-144.
- [10] Fried IL, Winter AA. Diagnosis and treatment of a tworooted maxillary lateral incisor. Periodontal Case Rep 1984; 6: 40-44.
- [11] Vire DE. Two-rooted maxillary lateral incisor. Oral Surg Oral Med Oral Pathol 1985; 59: 321.
- [12] Yoshikawa M, Hosomi T, Sakiyama Y, Toda T. Endodontic therapy for a permanent maxillary lateral incisor having two roots. J Osaka Dent Univ 1987; 21: 87-91.
- [13] Platt JA. A two-rooted maxillary lateral incisor. Gen Dent 1995; 43: 72.
- [14] Collins IJ. Maxillary lateral incisor with two roots. Aust Endod J 2001; 27: 37-38.
- [15] Ravindranath M, Neelakantan P, Subba Rao CV. Maxillary lateral incisor with two roots: a case report. Gen Dent 2011; 59: 68-69.
- [16] Singh Matta M. Two rooted maxillary lateral incisor: a case report. Iran Endod J 2012; 7: 215-218.
- [17] Lee MH, Ha JH, Jin MU, Kim YK, Kim SK. Endodontic treatment of maxillary lateral incisors with anatomi-

cal variations. Restor Dent Endod 2013; 38: 253-257.

- [18] Hosomi T, Yoshikawa M, Yaoi M, Sakiyama Y, Toda T. A maxillary central incisor having two root canals geminated with a supernumerary tooth. J Endod 1989; 15: 161-163.
- [19] Khojastehpour L, Khayat A. Maxillary Central Incisor with Two Roots: a Case Report. J Dent Tehran Univ Med Scien 2005; 2: 74-77.
- [20] Marending M, Peters OA, Zehnder M. Factors affecting the outcome of orthograde root canal therapy in a general dentistry hospital practice. Oral Surg Oral Med Oral Pathol Oral Radiol Endod 2005; 99: 119-124.
- [21] Orstavik D. Time-course and risk analyses of the development and healing of chronic apical periodontitis in man. Int Endod J 1996; 29: 150-155.
- [22] Farzaneh M, Abitbol S, Friedman S. Treatment outcome in endodontics: the Toronto study. Phases I and II: Orthograde retreatment. J Endod 2004; 30: 627-633.
- [23] Rajput A, Talwar S, Chaudhary S, Khetarpal A. Successful management of pulpo-periodontal lesion in maxillary lateral incisor with palatogingival groove using CBCT scan. Indian J Dent Res 2012; 23: 415-418.